

# Anatomy

A Photographic Atlas

Bearbeitet von  
Johannes W. Rohen, Chihiro Yokochi, Elke Lütjen-Drecoll

8 2015. Taschenbuch. 560 S. Paperback  
ISBN 978 3 7945 2982 7  
Format (B x L): 21 x 29,7 cm  
Gewicht: 2300 g

[Weitere Fachgebiete > Medizin > Vorklinische Medizin: Grundlagenfächer > Anatomie](#)

Zu [Leseprobe](#)

schnell und portofrei erhältlich bei

  
DIE FACHBUCHHANDLUNG

Die Online-Fachbuchhandlung [beck-shop.de](#) ist spezialisiert auf Fachbücher, insbesondere Recht, Steuern und Wirtschaft. Im Sortiment finden Sie alle Medien (Bücher, Zeitschriften, CDs, eBooks, etc.) aller Verlage. Ergänzt wird das Programm durch Services wie Neuerscheinungsdienst oder Zusammenstellungen von Büchern zu Sonderpreisen. Der Shop führt mehr als 8 Millionen Produkte.

# Contents



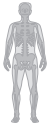

## 1 General Anatomy 1

<b>Position of the Inner Organs, Palpable Points, and Regional Lines</b> _____	2
<b>Planes and Directions of the Body</b> _____	4
<b>Osteology</b> _____	6
Skeleton of the Human Body _____	6
Bone Structure _____	8
Ossification of the Bones _____	9
<b>Arthrology</b> _____	10
Types of Joints _____	10
Architecture of the Joint _____	12
<b>Myology</b> _____	13
Shapes of Muscles _____	13
Structure of the Muscular System _____	14
<b>Comparative Imaging of Skeletal and Muscular Structures in MRI and X-Ray</b> _____	15
<b>Organization of the Circulatory System</b> _____	16
<b>Organization of the Lymphatic System</b> _____	17
<b>Organization of the Nervous System</b> _____	18



## 2 Head and Neck 19

<b>2.1 Skull</b> _____	20
<b>Bones of the Skull</b> _____	21
<b>Disarticulated Skull I</b> _____	24
Sphenoidal and Occipital Bones _____	24
Temporal Bone _____	26
Frontal Bone _____	28
<b>Calvaria</b> _____	29
<b>Base of the Skull</b> _____	30
<b>Skull of the Newborn</b> _____	35
<b>Median Sections through the Skull</b> _____	36
<b>Disarticulated Skull II</b> _____	38
Ethmoidal Bone _____	38
Ethmoidal and Palatine Bones _____	39
Palatine Bone and Maxilla _____	40
Sphenoidal, Ethmoidal, and Palatine Bones _____	43
Maxilla, Zygomatic Bone, and Bony Palate _____	45
Pterygopalatine Fossa and Orbit _____	46
Orbit, and Nasal and Lacrimal Bones _____	47
<b>Bones of the Nasal Cavity</b> _____	48
<b>Septum and Cartilages of the Nose</b> _____	49
<b>Maxilla and Mandible with Teeth</b> _____	50
<b>Deciduous and Permanent Teeth</b> _____	51
<b>Mandible and Dental Arch</b> _____	52
<b>2.2 Masticatory Apparatus and Muscles of the Head</b> _____	53
<b>Temporomandibular Joint</b> _____	54
<b>Ligaments of the Temporomandibular Joint</b> _____	55
<b>Temporomandibular Joint and Masticatory Muscles</b> _____	56
<b>Facial Muscles</b> _____	60
<b>Supra- and Infrahyoid Muscles</b> _____	62
<b>Section through the Cavities of the Head</b> _____	64
<b>Maxillary Artery</b> _____	65



## 2 Head and Neck

<b>2.3 Brain and Regions of the Head</b> _____	66	<b>Visual Apparatus</b> _____	134
<b>Brain and Cranial Nerves</b> _____	67	Orbit _____	134
Trochlear (N. IV), Facial (N. VII), Vestibulocochlear (N. VIII), Glossopharyngeal (N. IX), Vagus (N. X), Accessory (N. XI), and Hypoglossal (N. XII) Nerves _____	69	Lacrimal Apparatus and Lids _____	135
Trigeminal Nerve (N. V) _____	70	Extra-ocular Muscles _____	136
Facial Nerve (N. VII) _____	72	Layers of the Orbit _____	138
Connection with the Brain Stem _____	73	Eye Accommodation _____	140
Optic (N. II), Oculomotor (N. III), Trochlear (N. IV), Ophthalmic (N. V <sub>1</sub> ), and Abducent (N. VI) Nerves _____	74	Macula and Vessels of the Eye _____	141
Base of the Skull with Cranial Nerves _____	76	Visual Pathway and Areas _____	142
<b>Regions of the Head</b> _____	78	<b>2.5 Nasal and Oral Cavities</b> _____	145
Lateral Region _____	78	<b>Nasal Cavity</b> _____	146
Retromandibular Region _____	82	Paranasal Sinuses _____	146
Para- and Retropharyngeal Regions _____	85	Nerves and Arteries _____	148
<b>2.4 Brain and Sensory Organs</b> _____	86	<b>Sections through the Nasal and Oral Cavities</b> _____	150
<b>Scalp and Meninges</b> _____	87	<b>Oral Cavity</b> _____	152
<b>Meninges</b> _____	88	Hyoid Bone and Muscles _____	152
Dura Mater and Dural Venous Sinuses _____	88	Submandibular Triangle _____	154
Dura Mater _____	90	Salivary Glands _____	155
Pia Mater and Arachnoid _____	91	<b>2.6 Neck and Organs of the Neck</b> _____	156
<b>Brain</b> _____	92	<b>Median Sections through the Head and Neck</b> _____	157
Median Sections _____	92	<b>Muscles of the Neck</b> _____	158
Arteries and Veins _____	94	<b>Larynx</b> _____	160
Arteries _____	95	Cartilages and Hyoid Bone _____	160
Arteries and the Arterial Circle of Willis _____	100	Muscles _____	162
Cerebrum _____	101	Vocal Folds _____	163
Cerebellum _____	104	Nerves _____	164
Dissections _____	106	<b>Larynx and Oral Cavity</b> _____	165
Limbic System _____	109	<b>Pharynx</b> _____	166
Hypothalamus _____	110	Muscles _____	168
Subcortical Nuclei _____	111	<b>Vessels of the Head and Neck</b> _____	170
Ventricular System _____	114	Arteries _____	170
Brain Stem _____	116	Arteries and Veins _____	172
Coronal and Cross Sections _____	118	Veins _____	173
Horizontal Sections _____	120	Lymph Vessels and Nodes _____	174
<b>Auditory and Vestibular Apparatus</b> _____	124	<b>Regions of the Neck</b> _____	176
Temporal Bone _____	127	Anterior Region _____	176
Middle Ear _____	128	Lateral Region _____	180
Auditory Ossicles _____	130		
Internal Ear _____	131		
Auditory Pathway and Areas _____	133		



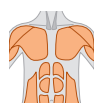

### 3 Trunk

189

<b>Skeleton</b> _____	190
<b>Head and Vertebral Column</b> _____	193
Joints Connecting to the Head _____	194
Cervical Vertebral Column _____	196
<b>Vertebrae</b> _____	198
Vertebral Joints _____	200
<b>Thorax and Vertebral Column</b> _____	201
Costovertebral Joints and Intercostal Muscles _____	204
Costovertebral Joints _____	205
<b>Ligaments of the Vertebral Column</b> _____	206
<b>Surface Anatomy of the Anterior Body</b> _____	208
Female _____	208
Male _____	209
<b>Thoracic Wall</b> _____	210
<b>Thoracic and Abdominal Walls</b> _____	212
Vessels and Nerves _____	218
<b>Inguinal Region</b> _____	221
Male _____	221
Female _____	224
<b>Surface Anatomy of the Back</b> _____	225
<b>Back</b> _____	226
Muscles _____	226
Nerves _____	230
<b>Spinal Cord</b> _____	234
Intercostal Nerves _____	236
Lumbar Plexus _____	237
<b>Lumbar Part of the Vertebral Column and Spinal Cord</b> _____	238
<b>Vertebral Canal and Spinal Cord</b> _____	240
Median Sections _____	241
<b>Nuchal Region</b> _____	242



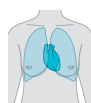

### 4 Thoracic Organs

251

<b>Position of the Thoracic Organs</b> _____	252
<b>Respiratory System</b> _____	254
Bronchial Tree _____	254
Projections of Lungs and Pleura _____	256
Lungs _____	257
Bronchopulmonary Segments _____	258
<b>Heart</b> _____	260
Position of Heart and Related Vessels _____	260
Isolated Heart _____	262
Function _____	264
Valves _____	266
Direction of Blood Flow _____	268
Conducting System _____	269
Coronary Arteries _____	270
Fetal Circulatory System _____	272
<b>Regional Anatomy of the Thoracic Organs</b> _____	274
Internal Thoracic Vein and Artery _____	274
Anterior Mediastinum and Pleura _____	275
Thymus _____	276
Heart _____	278
Pericardium _____	282
Pericardium and Epicardium _____	283
<b>Posterior Mediastinum</b> _____	284
Mediastinal Organs _____	284
<b>Diaphragm</b> _____	292
<b>Coronal Sections through the Thorax</b> _____	294
<b>Horizontal Sections through the Thorax</b> _____	296
<b>Mammary Gland</b> _____	298



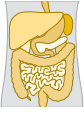

## 5 Abdominal Organs

299

<b>Position of the Abdominal Organs</b> _____	300
<b>Anterior Abdominal Wall</b> _____	301
<b>Stomach</b> _____	302
<b>Pancreas and Bile Ducts</b> _____	304
<b>Liver</b> _____	307
<b>Spleen</b> _____	309
<b>Vessels of the Abdominal Organs</b> _____	310
Vessels of Upper Abdominal Organs and Small Intestine _____	310
Portal Circulation _____	313
Mesenteric Artery and Vein _____	314
Vessels of Retroperitoneal Organs _____	315
<b>Dissection of the Abdominal Organs</b> _____	316
Colon, Cecum, and Vermiform Appendix _____	317
Mesentery, Duodenojejunal Flexure, and Ileocecal Valve _____	318
Upper Abdominal Organs _____	319
Lower Abdominal Organs _____	324
<b>Posterior Abdominal Wall</b> _____	326
Pancreas and Bile Ducts _____	326
Pancreas, Bile Ducts, Spleen, and Liver _____	327
Root of the Mesentery and Peritoneal Recesses _____	328
<b>Horizontal Sections through the Abdominal Cavity</b> _____	330
<b>Midsagittal Sections through the Abdominal Cavity</b> _____	332



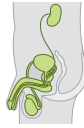

## 6 Retroperitoneal Organs

333

<b>Position of the Urinary Organs</b> _____	334
<b>Kidney</b> _____	336
Arteries _____	338
Arteries and Veins _____	339
<b>Retroperitoneal Region</b> _____	340
Urinary System _____	340
Lymph Vessels and Nodes _____	342
Arteries _____	344
Vessels and Nerves _____	345
Autonomic Nervous System _____	346
<b>Male Urogenital System</b> _____	348
<b>Male Genital Organs (isolated)</b> _____	350
<b>Male External Genital Organs</b> _____	352
Penis _____	354
<b>Male Internal Genital Organs</b> _____	355
Testis and Epididymis _____	355
Accessory Glands _____	356
<b>Pelvic Cavity in the Male</b> _____	357
Coronal Sections _____	357
Vessels of the Pelvic Organs _____	358
Vessels and Nerves of the Pelvic Organs _____	361
<b>Urogenital and Anal Regions in the Male</b> _____	362
<b>Female Urogenital System</b> _____	366
<b>Female Genital Organs (isolated)</b> _____	368
<b>Female Internal Genital Organs</b> _____	370
Uterus and Related Organs _____	371
Arteries and Lymph Vessels _____	372
<b>Female External Genital Organs</b> _____	373
<b>Inguinal Region and Female External Genital Organs</b> _____	374
<b>Urogenital and Anal Regions in the Female</b> _____	375
<b>Pelvic Cavity in the Female</b> _____	378
Coronal and Horizontal Sections _____	378



**7 Upper Limb** 380

<b>Skeleton of the Shoulder Girdle and Thorax</b>	381
Scapula and Clavicle	383
<b>Skeleton of the Shoulder Girdle and Humerus</b>	384
Humerus	385
<b>Skeleton of the Forearm</b>	386
<b>Skeleton of the Forearm and Hand</b>	387
<b>Skeleton of the Hand</b>	388
<b>Joints and Ligaments of the Shoulder</b>	390
<b>Joints and Ligaments of the Elbow</b>	391
<b>Ligaments of the Hand and Wrist</b>	392
<b>Muscles of the Shoulder and Arm</b>	394
Dorsal Muscles	394
Pectoral Muscles	396
<b>Muscles of the Arm</b>	398
<b>Muscles of the Forearm and Hand</b>	400
Flexor Muscles	400
Extensor Muscles	404
<b>Muscles of the Hand</b>	406
<b>Arteries</b>	408
<b>Veins</b>	410
<b>Nerves</b>	411
<b>Surface Anatomy of the Upper Limb</b>	413
Posterior and Lateral Aspects	413
Anterior Aspect	414
<b>Neck and Shoulder</b>	415
<b>Shoulder</b>	416
Posterior Region	416
Anterior Region	418
<b>Shoulder and Arm</b>	420
<b>Axillary Region</b>	422
<b>Brachial Plexus</b>	425
<b>Arm</b>	426
<b>Cubital Region</b>	428
<b>Forearm and Hand</b>	432
Posterior Region	432
Anterior Region	434
<b>Hand</b>	436
Posterior Region	436
Anterior Region	440
<b>Sections through the Upper Limb</b>	444



**8 Lower Limb** 446

<b>Skeleton of the Pelvic Girdle and Lower Limb</b>	447
<b>Skeleton of the Pelvis</b>	448
<b>Bones of the Pelvis</b>	452
<b>Bones of the Hip Joint</b>	454
<b>Femur</b>	455
<b>Skeleton of the Leg</b>	456
<b>Bones of the Knee Joint</b>	457
<b>Skeleton of the Foot</b>	458
<b>Ligaments of the Pelvis and Hip Joint</b>	460
<b>Knee Joint</b>	462
<b>Ligaments of the Knee Joint</b>	463
<b>Joints of the Ankle</b>	465
<b>Ligaments of the Foot</b>	466
<b>Muscles of the Thigh</b>	468
Adductor Muscles	468
Gluteal Muscles	470
Flexor Muscles	471
<b>Muscles of the Leg</b>	473
Flexor Muscles	473
<b>Muscles of the Leg and Foot</b>	474
Deep Flexor Muscles	476
Extensor Muscles	478
<b>Muscles of the Foot</b>	479
<b>Arteries</b>	482
<b>Veins</b>	484
<b>Nerves</b>	486
Lumbosacral Plexus	487
<b>Surface Anatomy of the Lower Limb</b>	488
Posterior Aspect	488
Anterior Aspect	489
<b>Thigh</b>	490
Anterior Region	490
<b>Gluteal Region</b>	494
<b>Thigh</b>	496
Posterior Region	496
<b>Knee and Popliteal Fossa</b>	498
<b>Crural Region</b>	501
<b>Crural Region and Foot</b>	504
<b>Foot</b>	507
Posterior Region	507
Anterior Region	510
<b>Sections through the Lower Limb</b>	514

<b>Index</b>	517
--------------	-----